Página 1

Página 1

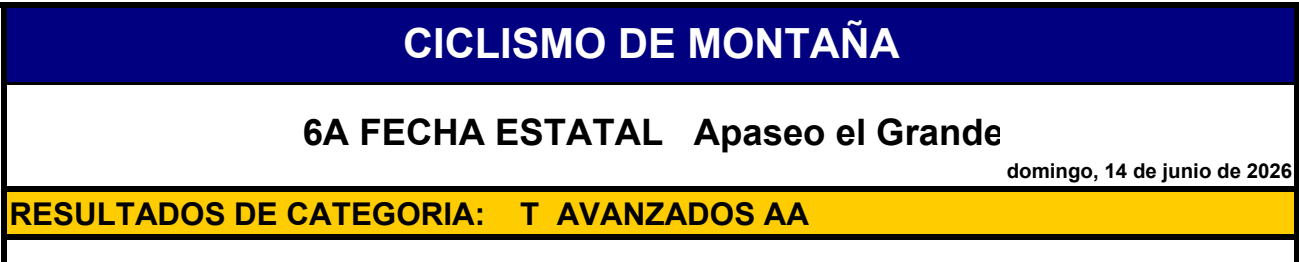

Página 1

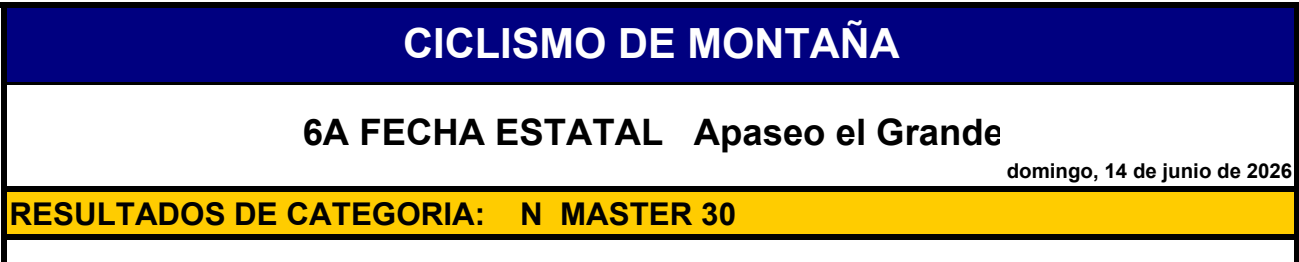

Página 1



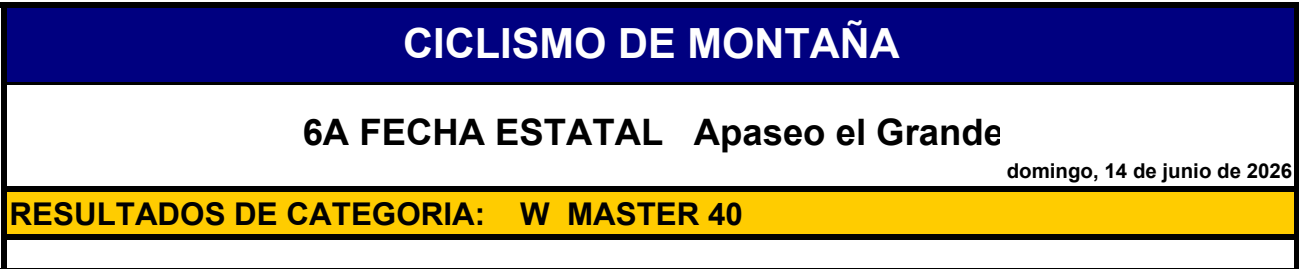

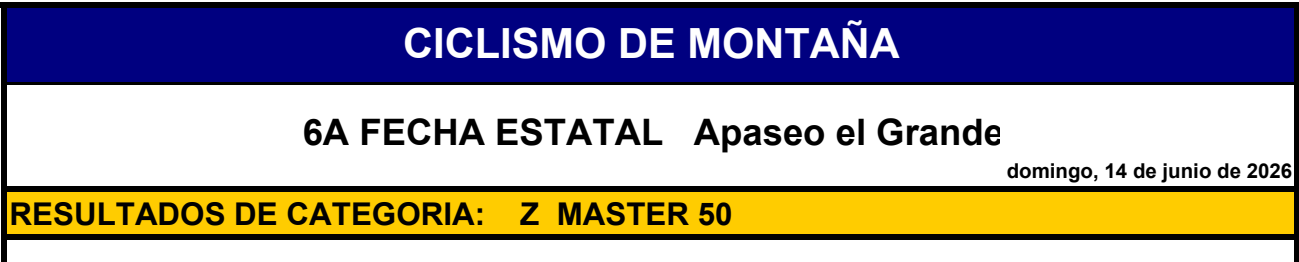

--

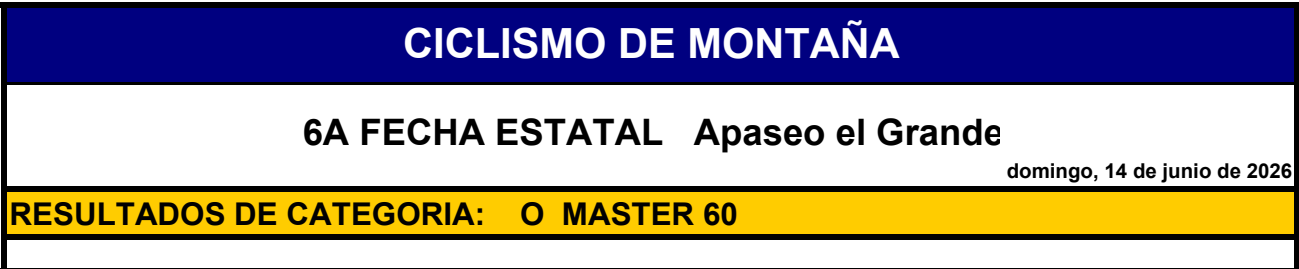

Página 1



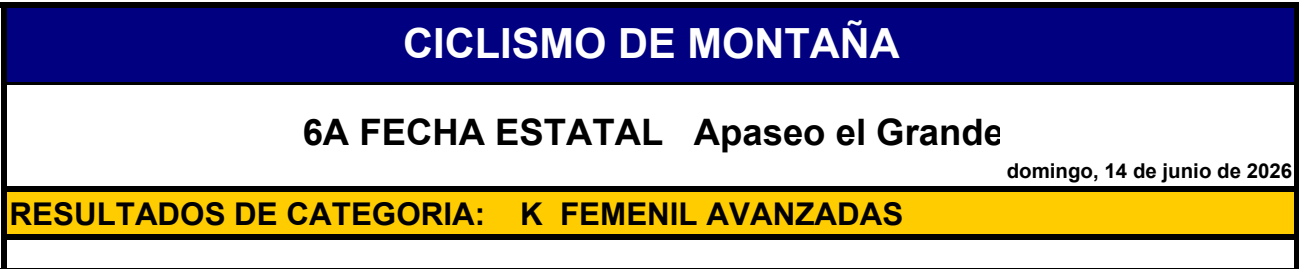

--

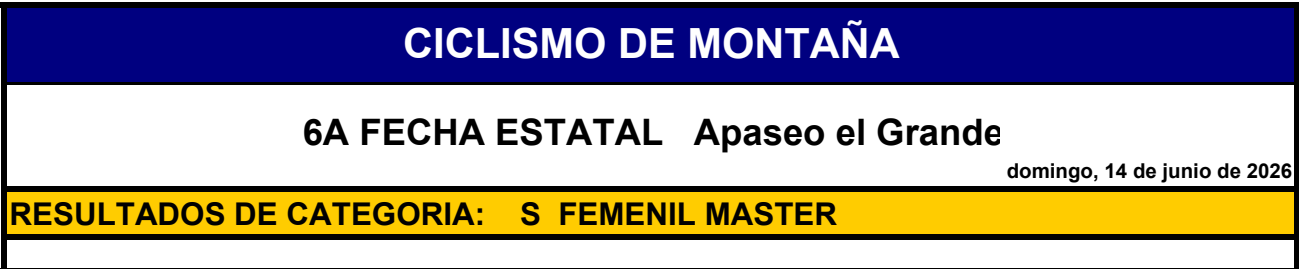

Página 1



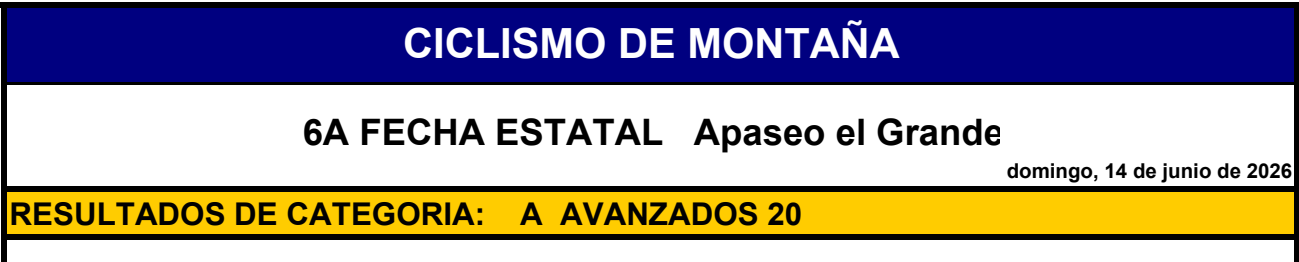

--



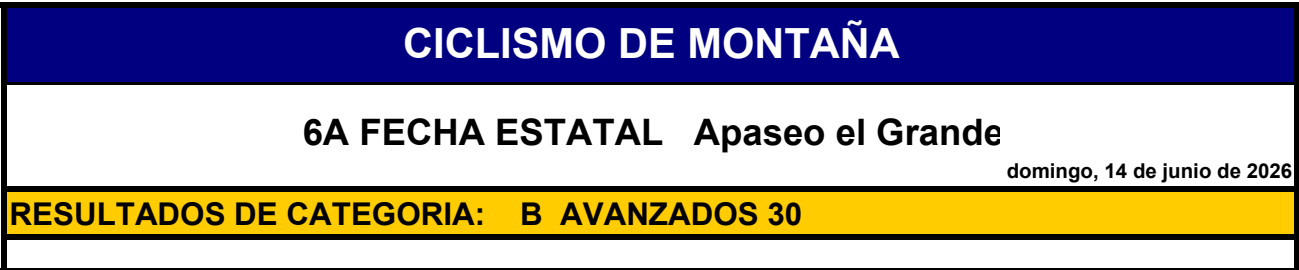

--



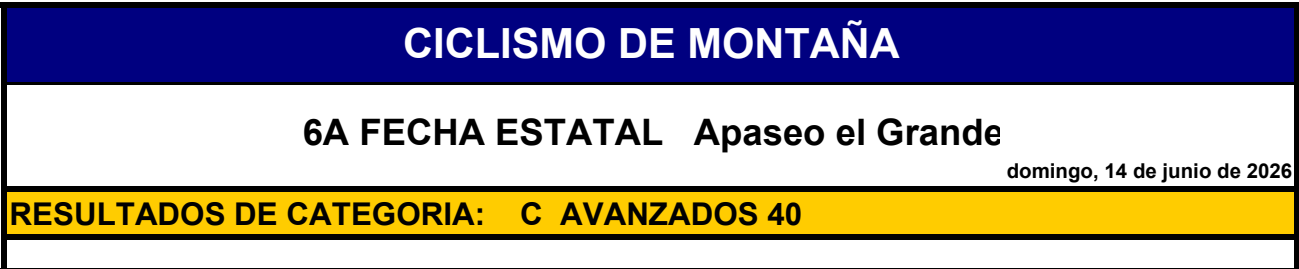

--

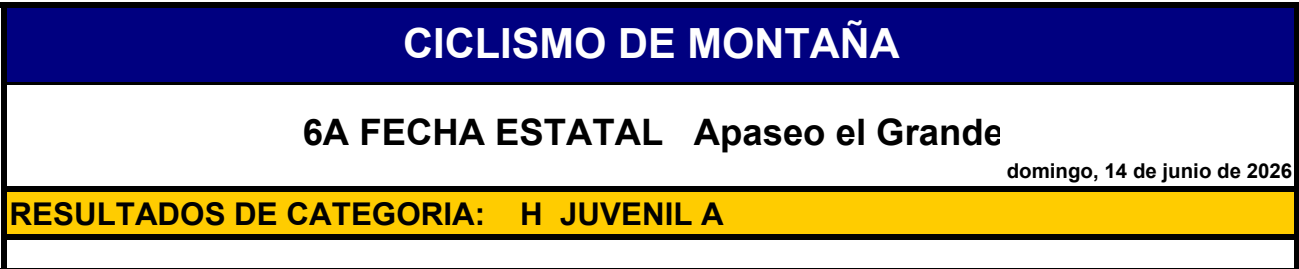

Página 1



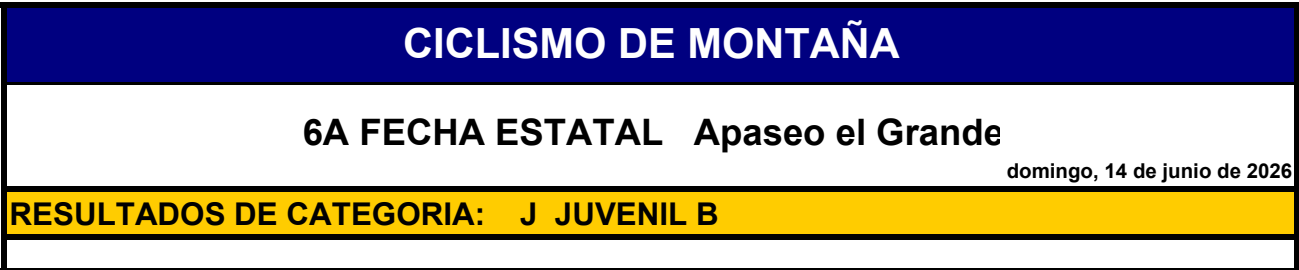

--

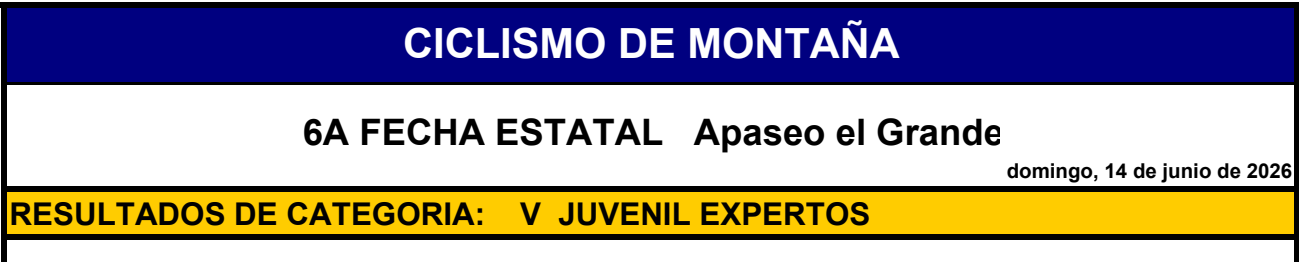

Página 1



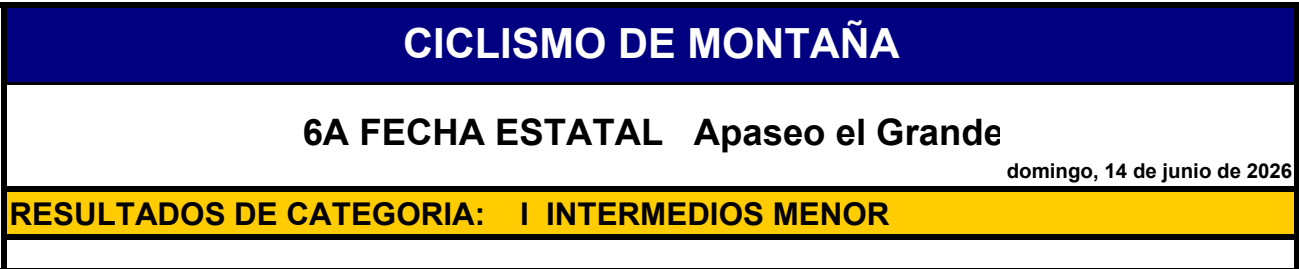

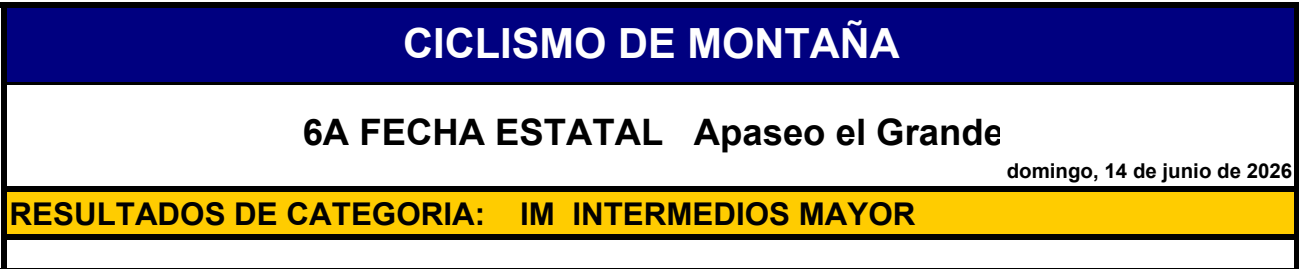

Página 1

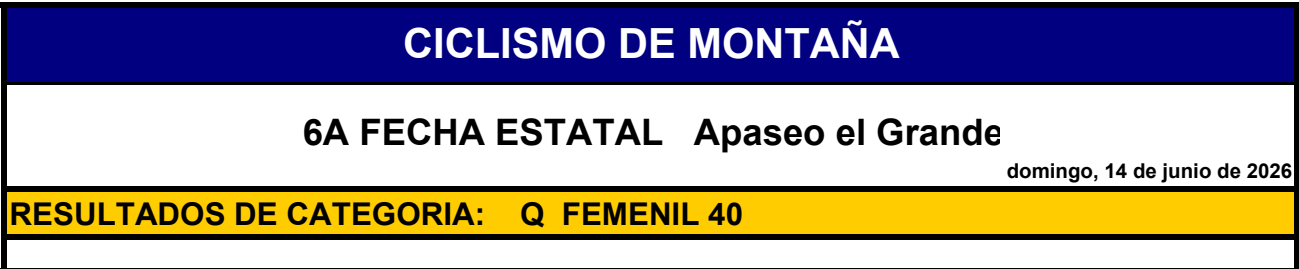

Página 1

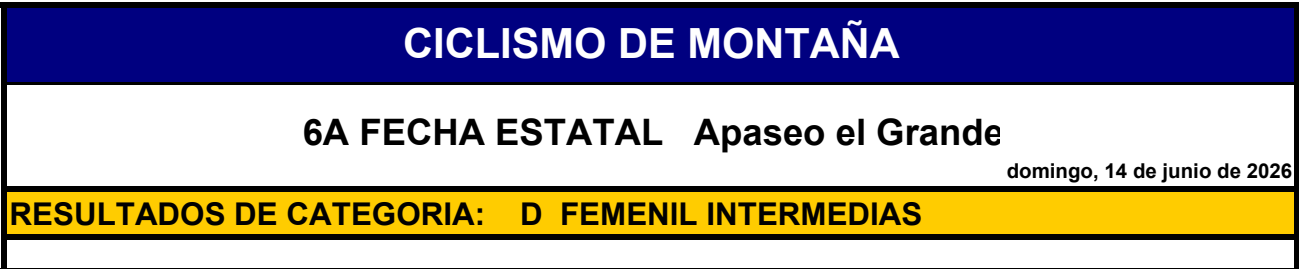

Página 1

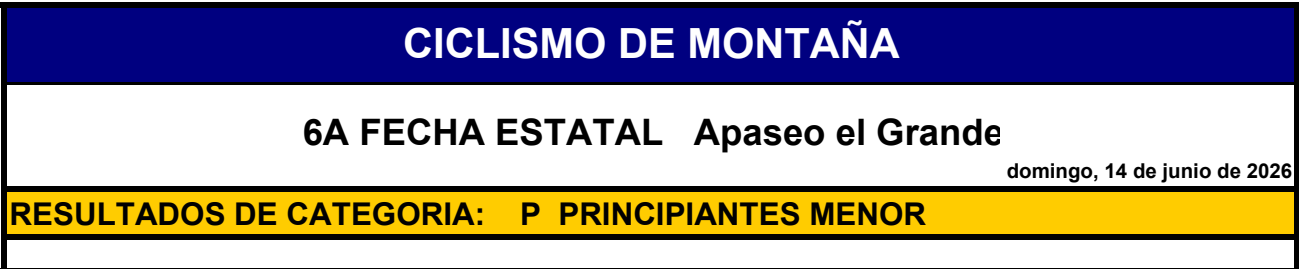

[illegible]

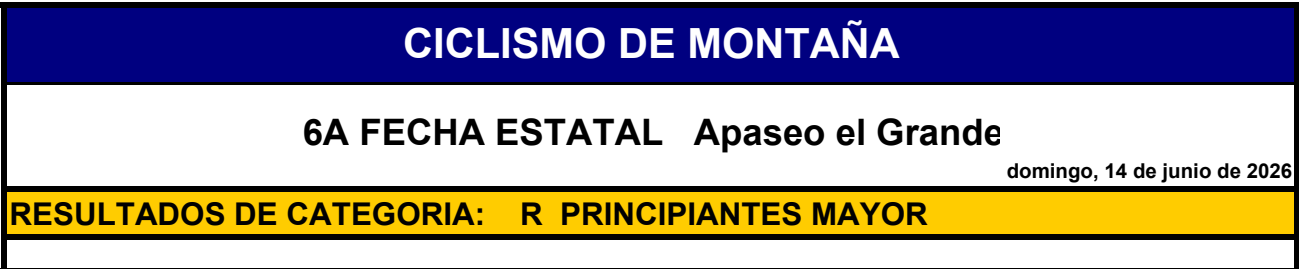

Página 1

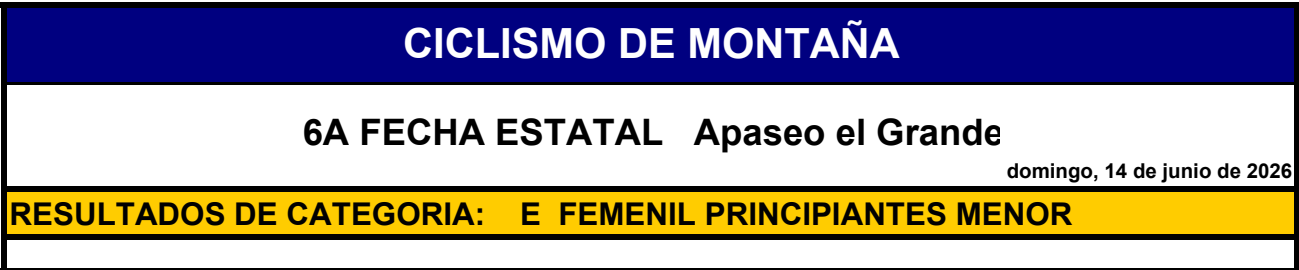

[illegible]



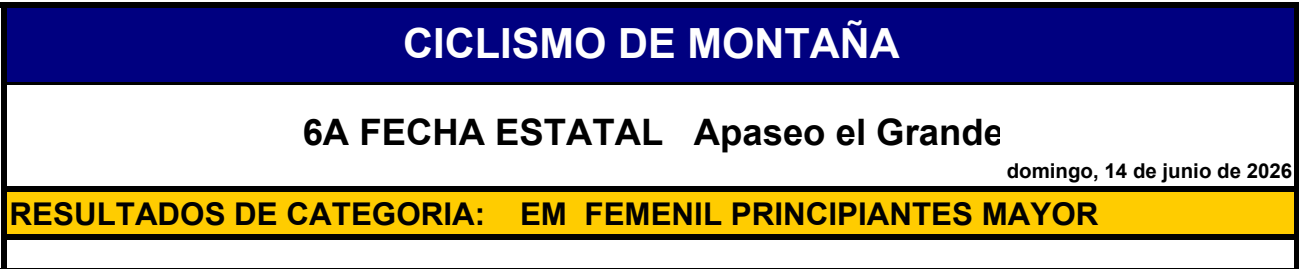

Case No.	Case Name	Case Type	Case Status	Case Date	Case Time	Case Location	Case Description	Case Notes	Case Comments
1	John Doe	Medical	Open	2023-01-01	10:00	Room 101	John Doe, 45 years old, male, presented with chest pain and shortness of breath. Vital signs: BP 120/80, HR 90, RR 20, SpO2 98%.	ECG: Sinus tachycardia. CXR: Clear lungs. Lab: Troponin I 0.02, Creatinine 1.2.	Admitted to the medical ward for further evaluation and treatment.
2	Jane Smith	Medical	Closed	2023-01-02	14:30	Room 202	Jane Smith, 60 years old, female, presented with abdominal pain and nausea. Vital signs: BP 110/70, HR 80, RR 18, SpO2 96%.	ECG: Normal. CXR: No free air. Lab: Amylase 120, Lipase 40.	Discharged home with oral painkillers and anti-nausea medication.
3	Michael Brown	Medical	Open	2023-01-03	08:15	Room 303	Michael Brown, 30 years old, male, presented with a severe headache and vomiting. Vital signs: BP 130/90, HR 100, RR 22, SpO2 97%.	ECG: Sinus tachycardia. CXR: No abnormalities. Lab: Negative for toxicology.	Admitted to the medical ward for further evaluation and treatment.
4	Sarah Johnson	Medical	Closed	2023-01-04	16:45	Room 404	Sarah Johnson, 25 years old, female, presented with a fever and cough. Vital signs: BP 100/60, HR 70, RR 16, SpO2 95%.	ECG: Normal. CXR: Consolidation in the right lung. Lab: WBC 12,000, CRP 10.	Discharged home with antibiotics and cough syrup.
5	David Wilson	Medical	Open	2023-01-05	09:30	Room 505	David Wilson, 55 years old, male, presented with a fall and a laceration on his forehead. Vital signs: BP 140/100, HR 110, RR 20, SpO2 98%.	ECG: Sinus tachycardia. CXR: No abnormalities. Lab: Negative for toxicology.	Admitted to the medical ward for further evaluation and treatment.
6	Emily Davis	Medical	Closed	2023-01-06	11:00	Room 606	Emily Davis, 35 years old, female, presented with a sore throat and difficulty swallowing. Vital signs: BP 115/75, HR 85, RR 18, SpO2 96%.	ECG: Normal. CXR: No abnormalities. Lab: Negative for toxicology.	Discharged home with throat lozenges and painkillers.
7	Robert Miller	Medical	Open	2023-01-07	13:20	Room 707	Robert Miller, 70 years old, male, presented with confusion and a fever. Vital signs: BP 150/100, HR 120, RR 24, SpO2 94%.	ECG: Sinus tachycardia. CXR: No abnormalities. Lab: WBC 15,000, CRP 15.	Admitted to the medical ward for further evaluation and treatment.
8	Lisa Anderson	Medical	Closed	2023-01-08	15:10	Room 808	Lisa Anderson, 40 years old, female, presented with a rash and itching. Vital signs: BP 120/80, HR 90, RR 20, SpO2 98%.	ECG: Normal. CXR: No abnormalities. Lab: Negative for toxicology.	Discharged home with antihistamines and topical steroids.
9	James Taylor	Medical	Open	2023-01-09	07:45	Room 909	James Taylor, 65 years old, male, presented with a fall and a laceration on his arm. Vital signs: BP 135/95, HR 105, RR 21, SpO2 97%.	ECG: Sinus tachycardia. CXR: No abnormalities. Lab: Negative for toxicology.	Admitted to the medical ward for further evaluation and treatment.
10	Amanda White	Medical	Closed	2023-01-10	12:30	Room 1010	Amanda White, 20 years old, female, presented with a sore throat and difficulty swallowing. Vital signs: BP 110/70, HR 80, RR 18, SpO2 96%.	ECG: Normal. CXR: No abnormalities. Lab: Negative for toxicology.	Discharged home with throat lozenges and painkillers.





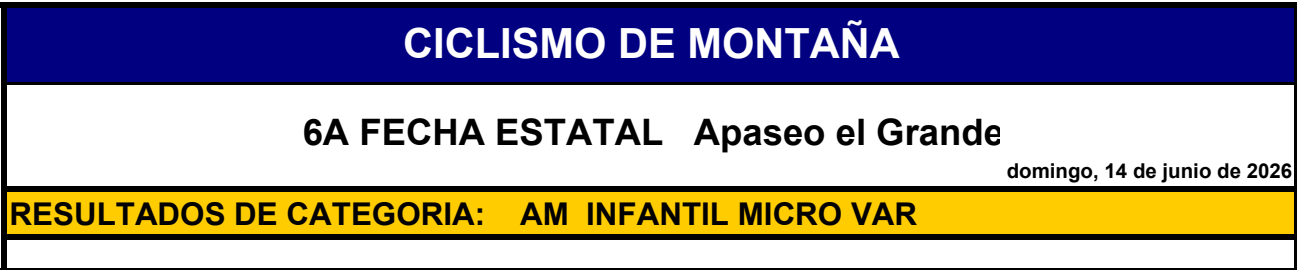

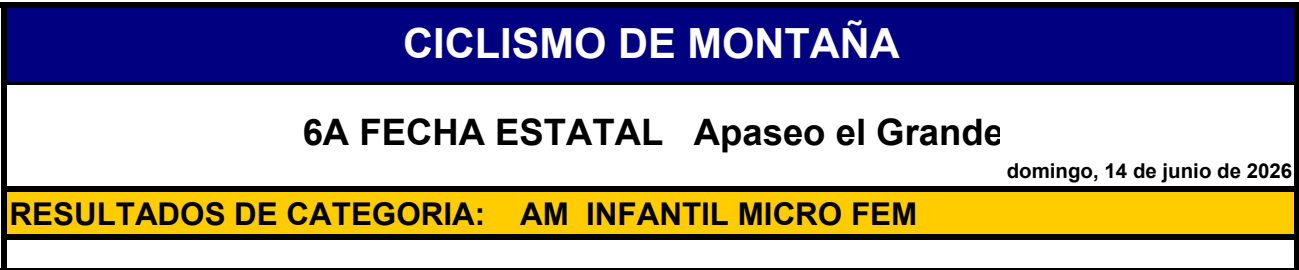

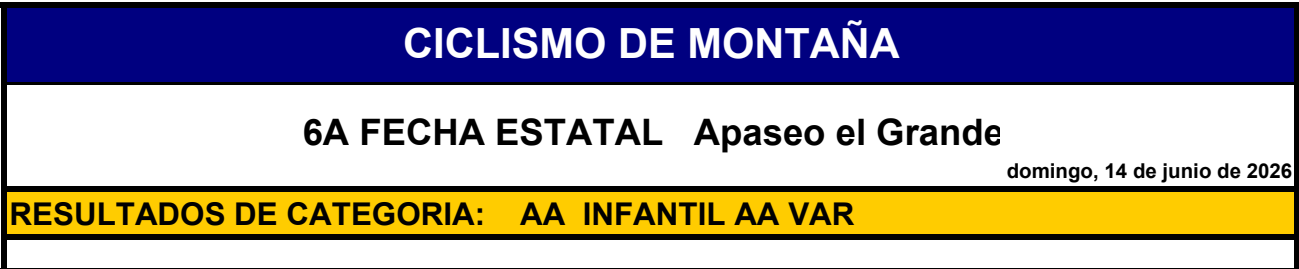

[illegible]

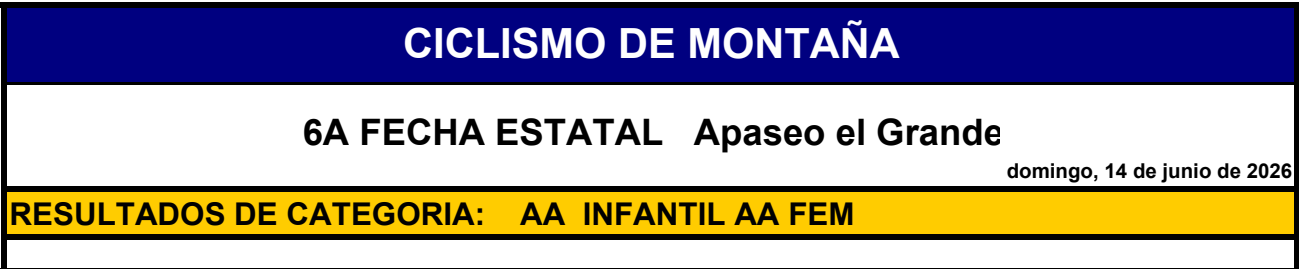

Página 1

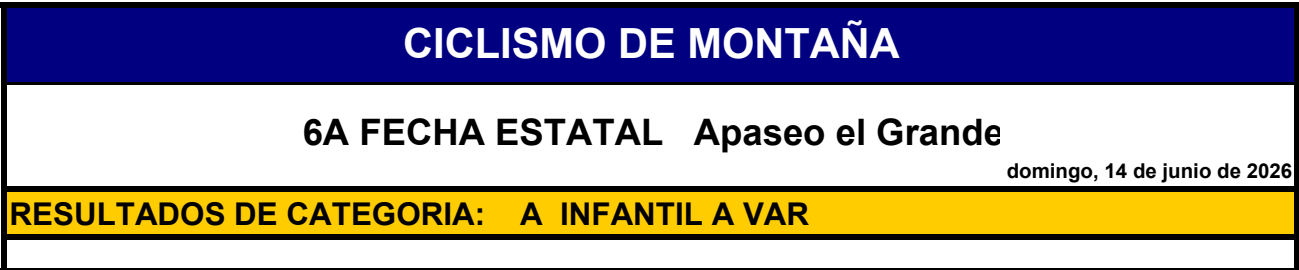

Página 1

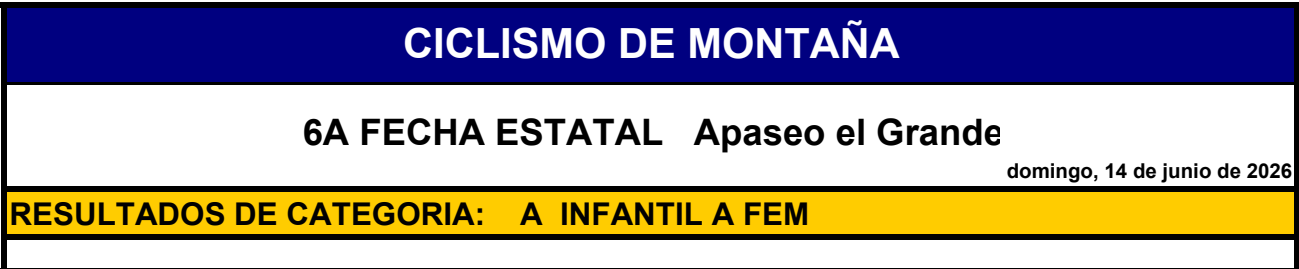

[illegible]

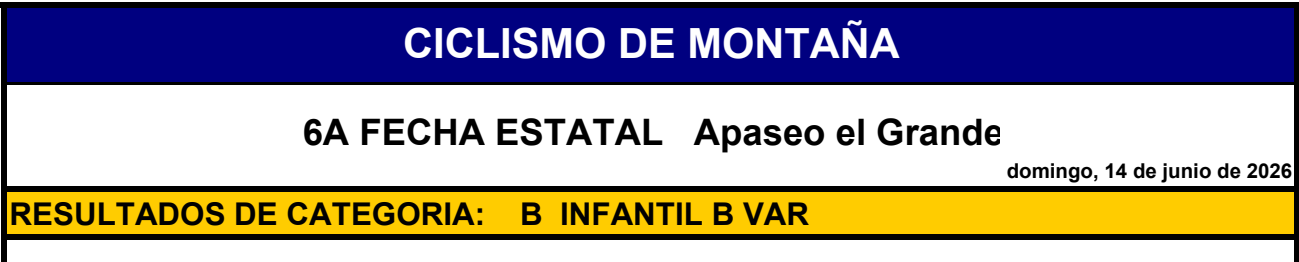

[illegible]

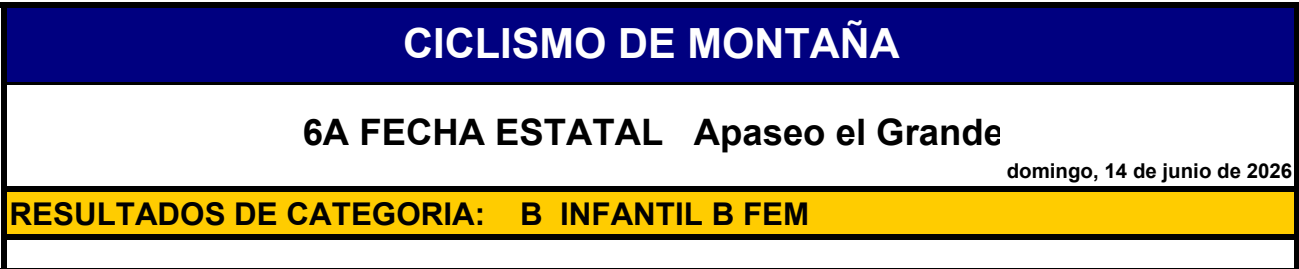

Página 1

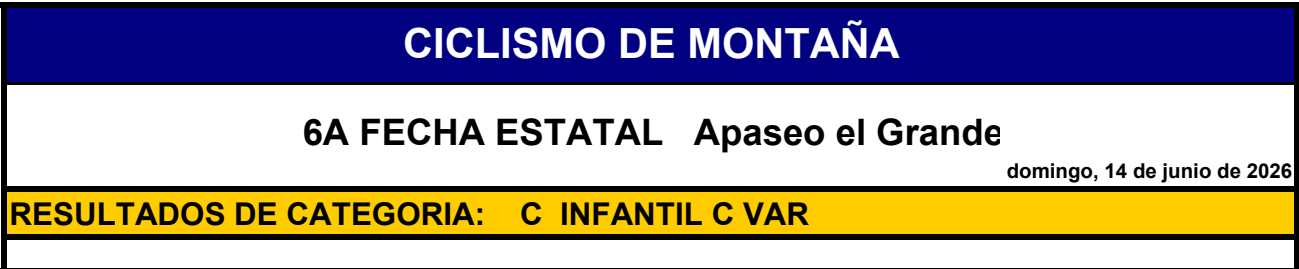

Página 1